

SCIENTIFIC REPORTS

OPEN

Longitudinal *in vivo* MRI in a Huntington's disease mouse model: Global atrophy in the absence of white matter microstructural damage

Jessica J. Steventon^{1,2,3,4}, Rebecca C. Trueman^{2,5}, Da Ma^{6,7}, Emma Yhnell^{2,3}, Zubeyde Bayram-Weston^{2,3}, Marc Modat⁶, Jorge Cardoso⁶, Sebastian Ourselin⁶, Mark Lythgoe⁷, Andrew Stewart⁴, Anne E. Rosser^{2,3,8} & Derek K. Jones^{1,3}

Huntington's disease (HD) is a genetically-determined neurodegenerative disease. Characterising neuropathology in mouse models of HD is commonly restricted to cross-sectional *ex vivo* analyses, beset by tissue fixation issues. *In vivo* longitudinal magnetic resonance imaging (MRI) allows for disease progression to be probed non-invasively. In the HdhQ150 mouse model of HD, *in vivo* MRI was employed at two time points, before and after the onset of motor signs, to assess brain macrostructure and white matter microstructure. *Ex vivo* MRI, immunohistochemistry, transmission electron microscopy and behavioural testing were also conducted. Global brain atrophy was found in HdhQ150 mice at both time points, with no neuropathological progression across time and a selective sparing of the cerebellum. In contrast, no white matter abnormalities were detected from the MRI images or electron microscopy images alike. The relationship between motor function and MR-based structural measurements was different for the HdhQ150 and wild-type mice, although there was no relationship between motor deficits and histopathology. Widespread neuropathology prior to symptom onset is consistent with patient studies, whereas the absence of white matter abnormalities conflicts with patient data. The myriad reasons for this inconsistency require further attention to improve the translatability from mouse models of disease.

Huntington's disease (HD) is an autosomal dominant neurodegenerative disease caused by a polyglutamine (CAG) repeat expansion on the huntingtin (HTT) gene¹. The discovery of the mutant HTT gene led to the development of genetic animal models which have a similar genetic defect to that seen in the human disease, allowing for the study of early pathological, cellular and molecular alterations caused by the mutation. Animal models provide a direct measure of neuropathology not possible in patients *in vivo*, and in comparison to patient cohorts, animal models can be experimentally controlled in terms of disease stage, number of CAG repeats and genetic background, reducing the inter-subject variance.

The longitudinal characterisation of HD mouse lines is crucial to understanding the timing, nature and severity of phenotype progression² and ultimately to be able to translate this to the human disease. A major benefit of

¹Cardiff University Brain Research Imaging Centre, School of Psychology, Cardiff University, Park Place, Cardiff, CF10 3AT, UK. ²Brain Repair Group, Life Science Building, 3rd Floor, School of Biosciences, Cardiff University, Museum Avenue, Cardiff, CF10 3AX, UK. ³Neuroscience and Mental Health Research Institute, Cardiff University, Hadyn Ellis Building, Cathays, Cardiff, CF24 4HQ, UK. ⁴Experimental MRI Centre, School of Biosciences, Cardiff University, Museum Avenue, Cardiff, CF10 3AX, UK. ⁵School of Life Sciences, Queen's Medical Centre, Nottingham University, Nottingham, NG7 2UH, UK. ⁶Centre for Medical Imaging Computing, University College London, London, UK. ⁷Centre for Advanced Biomedical Imaging, Division of Medicine, University College London, London, UK. ⁸Institute of Psychological Medicine and Neurology, School of Medicine, Hadyn Ellis Building, Maindy Road, Cathays, Cardiff CF24 4HQ, UK. Correspondence and requests for materials should be addressed to J.J.S. (email:steventonjj@cardiff.ac.uk)

animal models is that the whole disease course can be studied; in patients it is difficult to study structural brain changes *in vivo* in more advanced disease stages due to the incompatibility of chorea with magnetic resonance imaging (MRI). The majority of MRI studies using mouse models of HD have been cross-sectional. However, the primary value of pre-clinical (animal) MRI lies in the capability for within-subject longitudinal designs with increased power and experimental control to study the disease time course and evaluate therapeutic outcomes at different disease stages. Longitudinal MRI enables a region- and temporally-specific readout of neuropathology, which can inform on the design of future animal studies, allowing for the most appropriate mouse line to be selected.

Although the hallmark of HD is a selective loss of medium spiny neurons in the striatum, brain imaging studies have revealed white matter abnormalities at all disease stages in patients with HD^{3–6}. The use of animal models allows the cellular basis of these abnormalities to be explored, and recent work in the HdhQ140 model revealed increased axonal swelling at 12 months but not 6 months of age in homozygote Hdh^{Q140/Q140} mice, with no axonal pathology in heterozygote mice⁷. In the transgenic YFP(J16)-R6/2 model, marked degeneration of callosal axons was found prior to the onset of motor signs⁸. In contrast, previous work in a mouse model with a different YFP expression pattern (YFP(H)-R6/2) found no axonal disruption⁷, suggesting that axonal pathology is spatially and temporally selective and dependent on the specific genetic model of HD.

Diffusion MRI is a powerful method for non-invasive characterization of tissue microstructure, and is a valuable addition to longitudinal designs. However, whereas diffusion MRI is routinely used in human studies, it is technically challenging in the mouse brain, which is approximately 1000 times smaller. One issue is multiple white matter fibre orientations within a single imaging voxel, which cannot be resolved using the conventional diffusion tensor model⁹. We have shown that crossing fibres within an imaging voxel are present in the mouse brain (see Supplementary Figure S1), thus, using more sophisticated approaches which are capable of resolving crossing fibres will improve the sensitivity of diffusion tractography in the mouse brain.

Previous studies have used MRI to characterise neuropathological changes in transgenic mouse models of HD^{10,11} whereas in this work, we utilize a knock-in model where the genetic basis of HD is more precisely recapitulated. The HdhQ150 mouse model¹² was created by directly replacing the normal mouse endogenous CAG repeat length with an expanded 150 CAG sequence in the mouse Htt gene without affecting the rest of the endogenous sequence of the gene. The gene is not over-expressed and the use of the endogenous Hdh promoter means that a similar expression profile to that seen in the human condition is produced. The behavioural deficits of Hdh^{Q150/Q150} mice have previously been well characterised longitudinally^{2,13} with cognitive deficits evident prior to motor abnormalities just as in the human disease. *Ex vivo* histological analysis has shown that Hdh^{Q150/Q150} mice display many of the characteristics of the human disease including Htt aggregation that is most marked in the striatum but also evident to a lesser degree in the cortex, thalamus and hippocampus, along with neuronal intra-nuclear inclusions^{12,14}. These pathological changes are evident from around 5 months of age followed by striatal cell loss at 8 months of age¹⁴, prior to the onset of motor signs, in line with the human literature from the pre-symptomatic disease stage.

Despite firm evidence for grey matter pathology, it remains unclear whether white matter degeneration occurs in the HdhQ150 mouse model of HD. To address this question, we used *in vivo* MRI as a tool to investigate both macrostructure and microstructure pathology at both an early and late time point in the disease course.

Results

Reduced body weight in Hdh^{Q150/Q150} mice. A genotype \times time interaction was found for body weight (Greenhouse-Geisser corrected $F_{12.04,145.89} = 27.30$, $p < 0.001$, $\epsilon = 0.179$, Fig. 1). Hdh^{Q150/Q150} mice had reduced body weight compared to Hdh^{+/+} mice from 3 months of age (all $p < 0.05$). Modest non-significant correlations ($r > 0.3$, $p > 0.05$) with weight were found for the Open Field measures and for locomotion over 24 hours.

Survival and recovery from anaesthesia. There was no difference in survival between Hdh^{+/+} and Hdh^{Q150/Q150} from 0–7 months ($\chi^2 (1, n = 50) = 1.02$, $p > 0.05$) and from 7–19 months ($\chi^2 (1, n = 44) = 1.0$, $p > 0.05$). Genotype did not affect recovery from anaesthesia during the MRI session at 7 months old ($\chi^2 (1, n = 49) = 0.27$, $p > 0.05$), however at 19-months, Hdh^{Q150/Q150} mice were less likely to survive the scan ($\chi^2 (1, n = 38) = 4.02$, $p < 0.05$). Late stage behavioural tests and histological analyses are therefore based on correspondingly reduced and unequal group sizes.

Motor deficits are evident at 19 months old. Descriptive statistics are shown in Fig. 1.

Circadian-related activity. Habituation activity was measured over the first 2 hours; circadian-related activity was assessed over 24 hours. There was no effect of genotype on activity levels ($F_{1,26} = 0.003$, $p > 0.05$). With weight as a covariate, Hdh^{Q150/Q150} mice were more active than Hdh^{+/+} mice during both the light and dark phase ($F_{1,26} = 5.26$ and 4.49 respectively, $p < 0.05$).

Rotarod. Averaged over 2 trials, Hdh^{Q150/Q150} mice had a significantly shorter latency to fall from the rod, $t_{27} = 3.08$, $p < 0.01$.

Open Field Test. Total distance moved, time spent moving, velocity, and rearing frequency (standing on rear limbs) were significantly reduced in Hdh^{Q150/Q150} mice ($t_{20} = 2.39, 2.42, 2.31$ and 2.75 respectively, $p < 0.05$). With body weight as a covariate, the group differences were not significant, all $p > 0.05$. Analysis of the univariate main effects revealed that the difference was driven by Hdh^{Q150/Q150} mice engaging in rearing behaviour less frequently than Hdh^{+/+} mice ($F_{1,22} = 10.08$, $p < 0.05$).

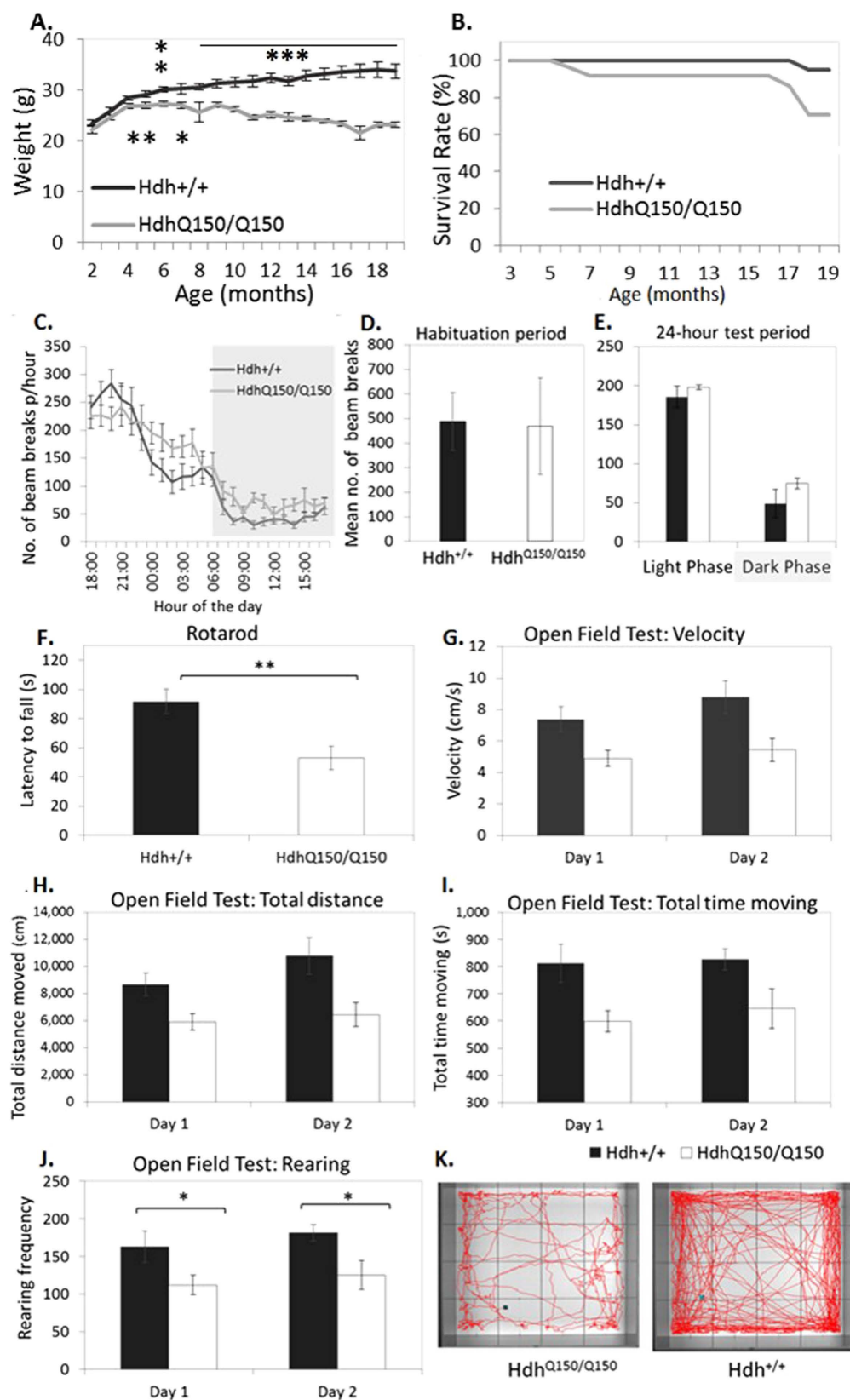

Figure 1. Behavioural Assessment at 19 months old. (A) Body weight. (B) Survival rates excluding cases related to anaesthesia. (C) Total number of beam breaks/hour over 24-hours. (D) Average number of beam breaks in the first 2 hours, and E: during the light and dark phase. (F) Latency to fall on Rotarod. (G–J) Open Field Test on consecutive days. (F) Movement maps made over 20-minutes by a single Hdh^{Q150/Q150} mouse and single Hdh^{+/+} mouse. Error bars = \pm standard error of the mean. * $p < 0.05$, ** $p < 0.01$, *** $p < 0.001$.

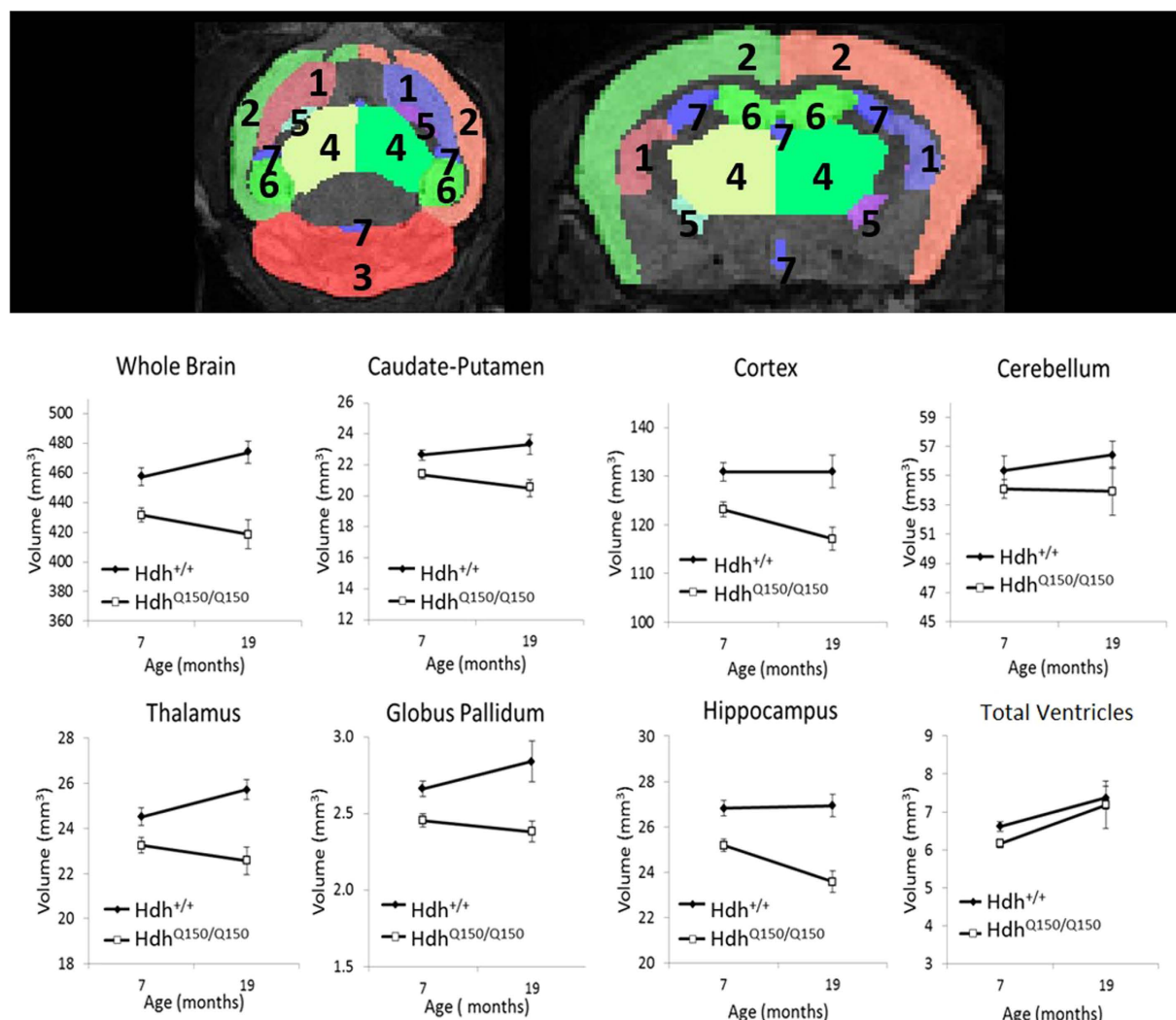

Figure 2. Longitudinal *in vivo* MRI atlas-based segmentation of T₂-weighted images. Top panel shows segmented ROI masks in the axial and coronal plane ([1] caudate-putamen; [2] cortex; [3] cerebellum; [4] thalamus; [5] globus pallidum; [6] hippocampus; [7] ventricles) overlaid on a T₂-weighted image from a 20-month old wild-type mouse. Absolute volumes presented as means \pm SEM.

Global atrophy in *Hdh*^{Q150/Q150} mice. Longitudinal *in vivo* MRI was conducted to measure volume loss and change in the *Hdh*^{Q150/Q150} mouse brain. Atlas-based segmentation was used to delineate regions of interest (ROIs). The total brain volume (TBV) of *Hdh*^{Q150/Q150} mice was significantly reduced compared to *Hdh*^{+/+} mice at both 7 months (-5.66%) and 19 months of age (-11.68%). After normalising the regional volumes for TBV, there were no volumetric differences between hemispheres (all $p > 0.05$), so the volumes of the left and right ROIs were summed.

The absolute volume of the caudate-putamen, thalamus, hippocampus, globus pallidum and cortex was significantly reduced in *Hdh*^{Q150/Q150} mice at both ages (all $p < 0.05$, see Fig. 2 and Table 1). However, there was no difference between mice in regional volumes normalised by TBV to account for global atrophy ($p > 0.05$, Table 1), with the exception of the cerebellum, which was selectively spared at both ages in *Hdh*^{Q150/Q150} mice. This suggests that volume loss in the *Hdh*^{Q150/Q150} mouse brain is global rather than region-specific and neuropathology occurs prior to the onset of motor signs.

In contrast to cortical volume loss, there was no difference in absolute or normalised cortical thickness in *Hdh*^{Q150/Q150} mice at 7 months old ($F_{1,42} = 1.37$, $p > 0.05$, Fig. 3). At 19 months old, the motor cortices in the *Hdh*^{Q150/Q150} mice were 8.7% thinner ($F_{1,26} = 12.49$, $p < 0.01$), whereas there was no effect of genotype on cortical thickness normalised by TBV ($F_{1,26} = 0.47$, $p > 0.05$).

Global volume loss is not progressive beyond 7 months in *Hdh*^{Q150/Q150} mice. Despite the smaller sample size at 19-months old (*Hdh*^{Q150/Q150} $n = 10$, *Hdh*^{+/+} $n = 17$), a repeated-measures ANOVA examined the effect of time on volume. TBV did not change with time ($F_{1,25} = 0.43$, $p > 0.05$) although there was a trend towards a time \times genotype interaction ($F_{1,25} = 7.75$, $p = 0.01$ uncorrected, $p > 0.05$). Ventricular volume increased with

Region	Volume	7 months			19 months		
		t	df	p	t	df	p
TBV		3.32	42	<0.005	4.51	26	<0.001
Caudate-Putamen	Absolute	4.08	42	<0.001	3.65	26	<0.005
	Normalised	1.56	42	>0.05	1.33	26	>0.05
Cortex	Absolute	3.06	42	<0.005	2.84	26	<0.01
	Normalised	0.08	42	>0.05	−0.5	26	>0.05
Cerebellum	Absolute	1.03	42	>0.05	0.3	26	>0.05
	Normalised	−2.82	42	<0.01	−3.29	26	<0.01
Thalamus	Absolute	3.48	42	<0.005	4.21	25	<0.001
	Normalised	1.11	42	>0.05	0.46	25	>0.05
Globus Pallidum	Absolute	3.09	38	<0.005	2.43	26	<0.05
	Normalised	1.37	38	>0.05	2.04	26	>0.05
Hippocampus	Absolute	3.6	42	<0.005	4.52	26	<0.001
	Normalised	0.6	42	>0.05	0.4	26	>0.05
Lateral Ventricles	Absolute	2.71	38	<0.05	1.42	26	>0.05
	Normalised	0.86	38	>0.05	−1.19	26	>0.05

Table 1. Outcome of t-tests between *Hdh*^{Q150/Q150} and *Hdh*^{+/+} mice for absolute volume and regional volumes normalised by total brain volume (TBV). df: degrees of freedom.

time ($F_{1,25} = 7.70$, $p < 0.05$). There was no effect of time on absolute volume of the caudate-putamen ($F_{1,25} = 2.65$, $p > 0.05$), thalamus ($F_{1,24} = 0.04$, $p > 0.05$), hippocampus ($F_{1,25} = 2.26$, $p > 0.05$), globus pallidum ($F_{1,22} = 0.08$, $p > 0.05$), and cortex ($F_{1,25} = 2.38$, $p > 0.05$). For all ROIs, with the exception of the cerebellum and ventricles, regional atrophy was found in *Hdh*^{Q150/Q150} mice (all $p < 0.005$).

From the MRI images, cortical thinning was found from 7- to 19-months old ($F_{1,24} = 7.09$, $p < 0.05$, Fig. 4), with a main effect of genotype ($F_{1,24} = 13.30$, $p < 0.05$) and no interaction between genotype and time, suggesting age affected both groups equally. Time interacted with cortical region; the most anterior cortical region (Bregma 1.10mm) was significantly thinner over time ($F_{1,24} = 21.58$, $p < 0.001$), with a more modest effect of time at Bregma −0.22 mm ($F_{1,24} = 11.48$, $p < 0.01$) and no difference at Bregma −1.06 mm and 0.14 mm (both $p > 0.05$).

Ex vivo evidence. For higher-resolution *ex vivo* images acquired at 20 months old, the cerebellum and brain stem were not included in the TBV measure due to artefacts related to *ex vivo* preparation, thus TBV is not directly comparable to the *in vivo* measurements. There were no genotype differences in TBV in the *ex vivo* images (4.08%, $F_{1,34} = 1.70$, $p > 0.05$). As with the *in vivo* MRI results, after accounting for TBV there were no laterality effects (all $p > 0.05$), so the left and right ROIs were summed. There were no genotype differences in the absolute or normalised volume of the caudate-putamen, thalamus, globus pallidum, neocortex, hippocampus and the ventricles (all $p > 0.05$).

In accordance with the *in vivo* results, the absolute motor cortices measured from *ex vivo* MRI images were 9.3% thinner in *Hdh*^{Q150/Q150} mice ($F_{1,33} = 12.57$, $p < 0.005$, Fig. 4). The motor cortices in the histologically stained sections were 5.4% thinner in *Hdh*^{Q150/Q150} mice compared to *Hdh*^{+/+} mice, but this did not meet statistical significance ($F_{1,13} = 0.48$, $p > 0.05$).

Tissue fixation produces lower estimates. Absolute volume was smaller in the *ex vivo* images at 20-months compared to the *in vivo* images acquired at 19-months in the caudate-putamen (−6.8%, $t_{24} = -2.19$, $p < 0.05$), thalamus (−7.3%, $t_{23} = -4.21$, $p < 0.001$) and hippocampus (−9.02%, $t_{24} = -3.68$, $p < 0.01$). There was no difference in the cortex (0.3%, $t_{19} = -1.0$, $p > 0.05$), and an increase in globus pallidum volume (15%, $t_{24} = 3.17$, $p < 0.01$). The cerebral cortices were thinner when measured in stained tissue sections compared to *ex vivo* MRI (Wilks' $\lambda = 0.117$, $F_{1,12} = 90.37$, $p < 0.001$).

HdhQ150 mice do not exhibit white matter microstructural abnormalities. Because of the sample size difference, white matter microstructure in the corpus callosum was examined separately at each age using t-tests. Mean values are shown in Fig. 4; at 7-months of age, prior to the onset of motor signs, there was no difference in tensor-based metrics, all $p > 0.05$. At 19-months of age when motor signs were evident, *Hdh*^{Q150/Q150} mice had reduced mean diffusivity (MD; $t_{31} = 2.31$, $p = 0.028$ uncorrected) and radial diffusivity (RD, $t_{31} = 2.43$, $p = 0.021$ uncorrected) compared to *Hdh*^{+/+} mice, however these differences did not survive multiple comparison correction (FDR-adjusted p -value > 0.05). Importantly, when the same statistical analyses were performed on tensor metrics corrected for CSF-related contamination¹⁵, the diffusivity differences observed between *Hdh*^{Q150/Q150} and *Hdh*^{+/+} were no longer significant (see Fig. 4 for comparison). For all DTI metrics and at both time points, there was a significant difference between uncorrected and corrected DTI metrics (all $p < 0.001$). This demonstrates the importance of accounting for partial volume effects when studying white matter microstructure in the presence of atrophy.

The free water fraction did not differ between *Hdh*^{Q150/Q150} and *Hdh*^{+/+} mice at 7 months (0.282 ± 0.011 and 0.281 ± 0.010 respectively, $t_{41} = -0.077$, $p > 0.05$), or 19 months (0.239 ± 0.014 and 0.253 ± 0.011 respectively; $t_{29} = 0.790$, $p > 0.05$). Albeit with a reduce sample size, a repeated measures ANOVA assessed change over

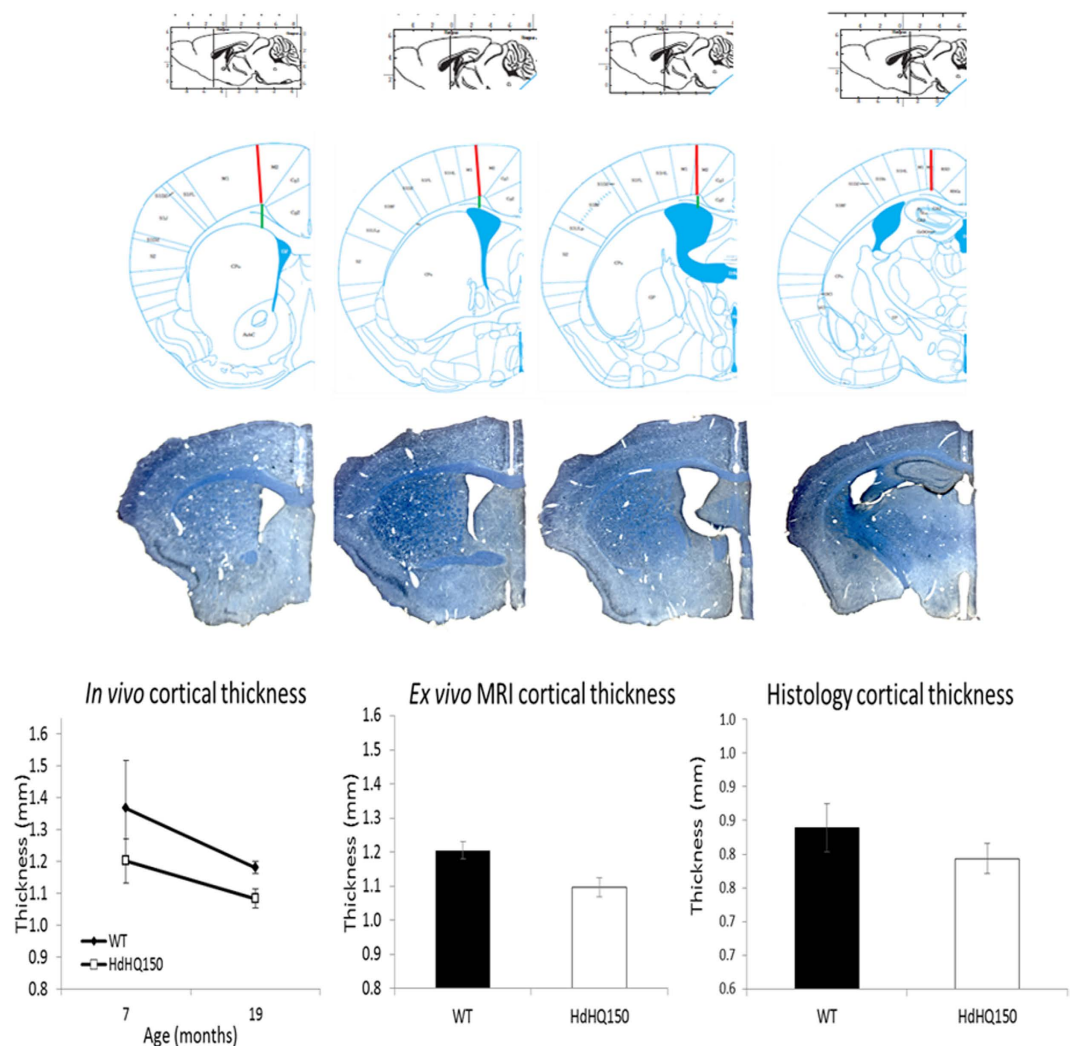

Figure 3. Top. Approximate Bregma positions for cortical thickness measures (red line = measurement). Bottom sections show representative stained sections for cortical thickness measures (blue = myelin). Graphs show cortical thickness measures from MRI images at different ages (left) and myelin-stained 40 μ m brain sections at 20 months old (right). WT: $Hdh^{+/+}$ mice; HdhQ150: $Hdh^{Q150/Q150}$ mice.

time. Fractional anisotropy (FA) was significantly reduced over time for both corrected and uncorrected data ($F_{1,27} = 16.17$ and 32.51 respectively, both $p < 0.005$), with no change in MD. There was a trend for a reduction in axial diffusivity (AD; λ_1) at 19-months compared to 7-months in the uncorrected data ($F_{1,29} = 7.64$, $p = 0.01$ uncorrected, FDR-adjusted $p > 0.05$), whereas there was no effect of time in corrected AD values ($F_{1,27} = 1.84$, $p > 0.05$). For all DTI measures, there was no interaction between genotype and time (all $p > 0.05$). Similarly, from the electron microscopy images, axon density in the genu, body and splenium of the corpus callosum was not affected by genotype (Table 2, all $p > 0.05$). The percentage of decompacted axons was highly variable in both groups of mice, with no genotype differences (all $p > 0.05$).

Relationship between neuropathology and behaviour. To reduce the number of planned comparisons, a correlational analysis probed the association between structure and motor measures where deficits were found in the $Hdh^{Q150/Q150}$ mice. Free water fraction in the corpus callosum was negatively correlated with rearing frequency (normalised for body weight) on the Open Field task in $Hdh^{+/+}$ mice ($r = -0.574$, $p < 0.05$) and not in $Hdh^{Q150/Q150}$ mice, $p > 0.05$.

Similarly, locomotion over 24-hours correlated with cortical volume for $Hdh^{+/+}$ mice ($r = 0.642$, $p < 0.05$) but not $Hdh^{Q150/Q150}$ mice, $r = 0.304$, $p > 0.05$. Rotarod performance in the $Hdh^{Q150/Q150}$ mice was associated with normalised thalamus volume ($r = -0.834$, $p < 0.05$), however the direction of effect was counterintuitive, with superior rotarod performance associated with reduced thalamus volume.

Discussion

Neuropathology in the HdhQ150 mouse model of HD has previously been characterised using *ex vivo* techniques² beset by methodological issues associated with tissue fixatives and inherently limited to cross-sectional

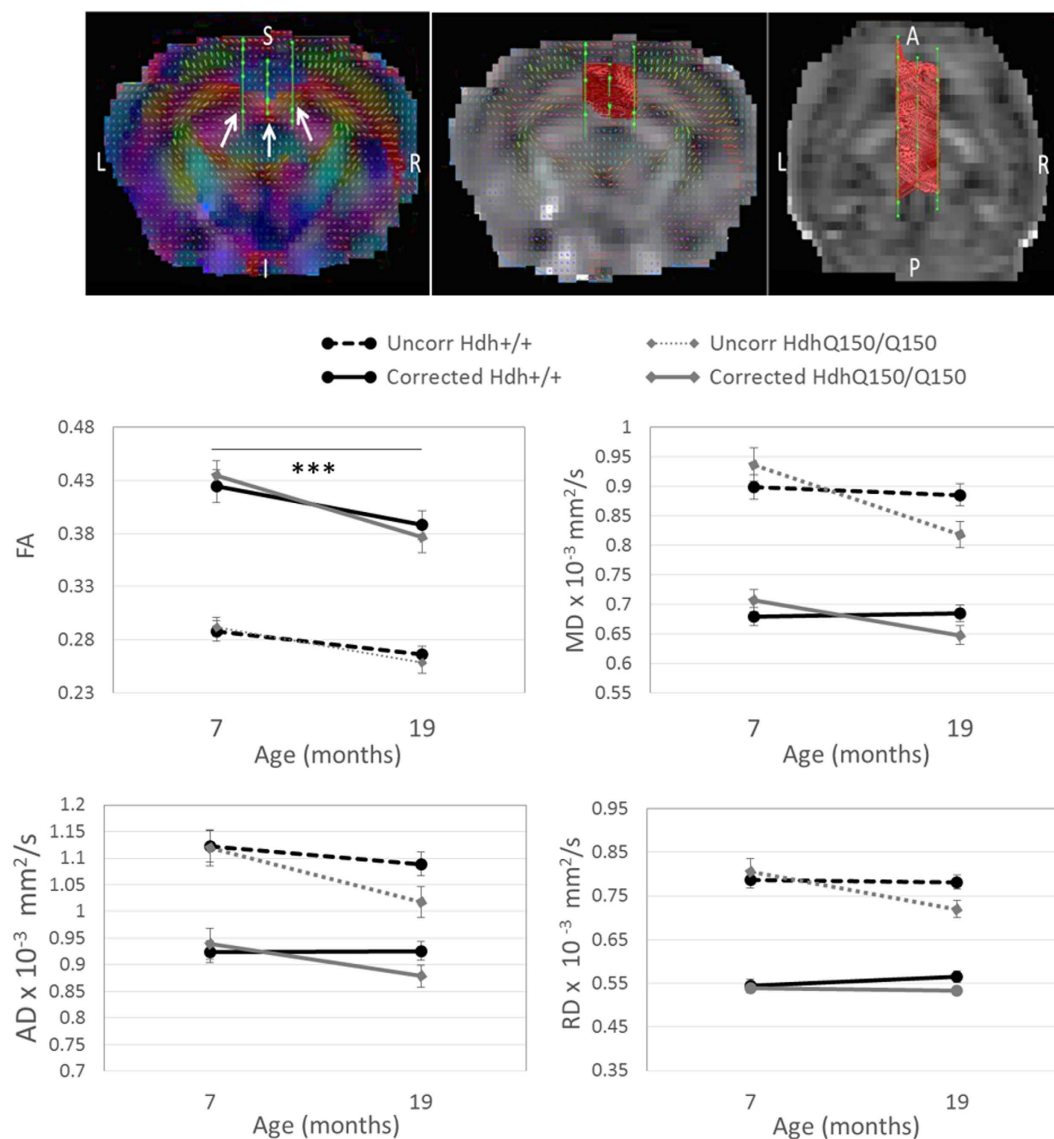

Figure 4. Tractography of the corpus callosum. Top Left: arrows indicate ROI placement in the coronal plane overlaid on a map colour-coded for the principal diffusion vector. Top middle (coronal) and top right (axial) panels shows tracts overlaid on a single subject FA map. Line graphs show DTI metrics before and after partial volume correction. Uncorr = uncorrected data, ***p < 0.005. N = 22/22 at 7-months; N = 19/14 at 19-months, for $Hdh^{+/+}/Hdh^{Q150/Q150}$ respectively.

		Number of fibers measured \pm S.D.			Mean axon density (axon/ μm^2) \pm S.D.		
		Genu	Body	Splenium	Genu	Body	Splenium
Total	$Hdh^{Q150/Q150}$	1224.4 \pm 201.0	1408 \pm 443.2	1213.4 \pm 414.9	0.75 \pm 0.11	0.86 \pm 0.26	0.74 \pm 0.24
	$Hdh^{+/+}$	1246.0 \pm 389.0	932.6 \pm 490.1	1199.4 \pm 547.0	0.67 \pm 0.29	0.57 \pm 0.28	0.73 \pm 0.32
% Decompacked (decompacted axons/total axons)							
Myelin decompaction	$Hdh^{Q150/Q150}$	70.4 \pm 35.5	146.6 \pm 93.3	126.2 \pm 108.7	5.96 \pm 2.8	11.22 \pm 6.8	12.99 \pm 12.5
	$Hdh^{+/+}$	60.0 \pm 49.3	90.4 \pm 66.7	140.6 \pm 140.7	7.13 \pm 6.3	12.89 \pm 9.7	10.62 \pm 9.7

Table 2. Axon fibre density and myelin structure in the corpus callosum of the $Hdh^{Q150/Q150}$ and $Hdh^{+/+}$ mouse obtained from electron microscopy images.

designs. In this first application of *in vivo* MRI to the Hdh^{Q150} model, total brain volume (TBV) was reduced at 7-months, prior to the onset of motor signs, and at 19-months of age, when motor signs were present. After accounting for global atrophy, localised atrophy and cortical thinning were not evident and the cerebellum was

relatively spared at both time points. White matter microstructural abnormalities were not detected in the corpus callosum at any age, in contrast to patient work and *ex vivo* analyses in alternative HD models^{7,8}.

The MRI analyses provides additional, unique information to histology, examining whole structures rather than selective slices through a structure. The results are in accordance with histological work in the same mouse model¹⁴, and further show that volume loss is global and not specific to the striatum from 7 months of age. The selective sparing of the cerebellum fits with an anterior-posterior pattern of pathology² although atrophy in specific cerebellar subregions has been observed in symptomatic HD patients¹⁶. The globalised atrophy observed agrees with work in pre-symptomatic gene carriers, where a smaller intracranial brain volume was found¹⁷.

Hdh^{Q150/Q150} mice had prominent motor deficits at 19-months. A novel finding was a relationship between rearing frequency and free water fraction along the corpus callosum, reconstructed from *in vivo* diffusion MRI data, in *Hdh*^{+/+} mice but not *Hdh*^{Q150/Q150} mice, suggesting a disturbed relationship between white matter structure and motor function in HD. MRI provides a unique opportunity to assess free water in the intact brain, and previous work has shown altered free water in HD⁵, schizophrenia¹⁸, brain injury¹⁹ and Parkinson's disease²⁰. Counterintuitively, larger thalami were associated with a shorter latency to fall on the rotarod specifically in *Hdh*^{Q150/Q150} mice. The direction of effect highlights the difficulty in interpreting volume measures which may be sensitive to numerous pathological processes aside from cell loss including cellular swelling or other inflammatory responses. This demonstrates that whereas MRI is highly sensitive to neuropathology, *ex vivo* histological measures provide biological specificity not currently possible with *in vivo* MRI.

No white matter microstructural changes were found in the *Hdh*^{Q150/Q150} mice despite corpus callosum abnormalities reported in pre-symptomatic and symptomatic HD participants^{5,21}. White matter anatomy differs between species²² and it is unclear if functional subdivisions exist in the mouse corpus callosum which may dilute effects when analysed as a homogenous structure. The lack of difference in axon density and myelin structure from the microscopy analysis corroborates the MRI result and suggests that the null finding is not due to insufficient sensitivity. However, the statistical tests conducted at the second *in vivo* time point showed a trend towards changes in the diffusivity metrics (MD and RD) in the corpus callosum. MD and RD were both reduced in *Hdh*^{Q150/Q150} mice although this difference was not significant after adjusting the p-value for multiple comparisons and CSF-related partial volume contamination. This highlights the importance of correcting for partial volume for reliable white matter microstructure characterisation. The results suggest that in comparison to marked grey matter atrophy early in the disease course, white matter abnormalities may be more subtle and occur later, requiring larger sample sizes to detect more modest effects. The microscopy analyses found no difference in axon density, count or myelin decompaction, yet further studies with higher-resolution images are necessary to examine myelin sheath thickness.

The lack of localised atrophy after accounting for global volume contrasts with patient studies²³. A change in volume over 12-months in the mouse does not readily translate to a period of time in humans, and conceivably an earlier time point in the mouse was necessary to capture localised changes. Interpreting reduced brain volume in terms of biophysical changes and in relation to previous immunohistochemistry findings is not straightforward due to differences in scale. Whereas the number of intra-nuclear inclusions increased with time in *Hdh*^{Q150/Q150} mice¹⁴, neuronal count was reduced from 6 months of age with no continued decline¹⁴. This absence of a progressive phenotype beyond 6 months combined with diffuse mutant *Htt* staining from an early age supports the pattern of results we observed.

Whole brain atrophy was found to be stable across time which may suggest that either widespread atrophy occurs early and is not progressive, or that the mutant gene affects development. A smaller intracranial volume has been reported in pre-symptomatic HD participants¹⁷ however progressive whole brain volume loss is evident in pre-symptomatic and symptomatic HD participants²⁴. Compared to *Hdh*^{+/+} mice, *Hdh*^{Q150/Q150} mice did not reach a normal mature adult weight, which, in combination with global brain atrophy at 7 months, may indicate abnormal developmental processes. The concept of mutant HTT affecting developmental processes is not new²⁵ with HTT regulating cortical neurogenesis²⁶. Thus, further study should be directed toward exploring the contribution of neurodevelopmental processes in HD.

Despite no difference in lifespan, *Hdh*^{Q150/Q150} mice were less tolerant of anaesthesia required for the MRI acquisition at 19-months old, with a significantly higher mortality rate. This could be explained by numerous factors, including a change in oxygen consumption rate affecting survival for hypoxemia, a difference in metabolic rate, thermoregulatory efficiency, or a difference in hepatic glycogen reserves in the aged *Hdh*^{Q150/Q150} mice. As mutant *Htt* is expressed throughout the entire body, it is likely that deficits in hepatic, renal and/or cardiac systems affected the response to anaesthesia; cardiac abnormalities have recently been shown in *Hdh*^{Q150/Q150} mice²⁷, and hepatic dysfunction is an area of recent research attention in HD²⁸. This highlights that the suitability of an anaesthetic procedure is dependent on mouse strain, age and weight²⁹ which is problematic in longitudinal studies where age and weight are not fixed.

Ex vivo volumetric measurements were significantly lower compared to *in vivo* measures, with some regions more severely affected, and were less sensitive to genotype effects. The chemical fixation and staining process resulted in a reduced sample size due to the removal of poor quality samples from the analysis, which may explain the different statistical findings. This suggests that a sole reliance on *ex vivo* techniques may underestimate or distort the spatial and temporal pattern of neuropathology. Whereas the MRI measurements came from both hemispheres, the immunohistochemistry and electron microscopy were conducted on one hemisphere each which can increase tissue damage during processing.

Concluding Comment

Here we demonstrate that longitudinal *in vivo* MRI has the sensitivity to detect disease-related macrostructural changes in a knock-in mouse model of HD. There was no evidence for white matter microstructural abnormalities at any age, validated with electron microscopy analyses, which contrasts with the patient literature. This

may suggest that the precision of genetic models to recapitulate neuropathology varies with tissue type. As with previous work¹⁰, the link between neuropathology and behavioural deficits was not clear, with evidence for a disturbed structure-function relationship in the HD mice for motor coordination. Investigations into other symptom modalities are required to ascertain the extent of structure-function disturbances.

Methods

Ethics statement. All procedures followed protocols in accordance with the United Kingdom Animals (Scientific Procedures) Act of 1986, approved by Cardiff University Ethical Review Process Committee, carried out under Home Office License 30/3036.

Animals. Homozygous *Hdh*^{Q150/Q150} mice were bred in-house using a heterozygous mutant × heterozygous mutant breeding regime on the 129/Ola × C57BL6/J background¹². Genotype was confirmed by tail tipping (Laragen Inc., Los Angeles, USA). Mean CAG repeat length on allele 1 was 147 ± 7 SD and 158 ± 5 on allele 2. In total, 25 *Hdh*^{Q150/Q150} male mice and 25 age-matched *Hdh*^{+/+} male mice were used.

Mice were housed in mixed genotype groups of between 1 and 3 mice with moderate enrichment, and subject to a 12-hour light: dark cycle with controlled room temperature ($21 \pm 3^\circ\text{C}$) and relative humidity ($60 \pm 3\%$). 7-months of age was selected to represent the pre-symptomatic disease stage, with the absence of motor signs; and 19 months of age was selected as the symptomatic time point. Fighting between cagemates due to long separation times during MRI scanning occurred at 7 months, thus all mice were individually housed thereafter. Mice were weighed monthly as progressive weight loss is a sign of disease progression and is a core feature of these mouse models³⁰.

Magnetic Resonance Imaging. The experimental design is shown in Supplementary Figure 3. Data were acquired on a 9.4 Tesla small bore (20 cm) Bruker Biospin system, equipped with BGA12-S (12 cm inner bore size, integrated shims) gradients. A transmit 1H 500 Watt echo-planar imaging (EPI) volume coil was used with a phased array 4-channel surface coil and Paravision software (version 5.1, Bruker Biospin).

In vivo longitudinal MRI. To improve animal health and recovery, 500 µl of glucose saline was administered via sub-cutaneous injection immediately prior to, and immediately after the MRI session. Animals were anaesthetised with isoflurane (5% for induction, 1.8–2.2% for maintenance, mixed with 100% oxygen) delivered at ~1 litre/minute. At 19 months, the long scan time was poorly tolerated, thus the scan was split into two sessions one week apart.

A 3D Turbo Rapid Acquisition with Refocused Echoes (RARE) T_2 -weighted scan was used both *in vivo* and *ex vivo*. The *in vivo* in-plane resolution was $120 \times 120 \mu\text{m}$ with a field of view (FOV) of $1.54 \times 1.54 \text{ cm}$, matrix of $128 \times 128 \times 64$, TR/TE = 1750/17.5 ms, bandwidth 50000 Hz, RARE factor of 4, 1 average, and an acquisition time of approximately 1 hour 8 minutes. For the *ex vivo* sequence, the image resolution was $60 \mu\text{m}^3$ with the following parameters: FOV $1.54 \text{ cm} \times 1.54 \text{ cm} \times 1.02 \text{ cm}$, matrix = $256 \times 256 \times 168$, TR/TE = 1750/17.5 ms, bandwidth 50000 Hz, RARE factor of 4, 3 averages, with an acquisition time of 11 hours.

At both *in vivo* time points, a multi-shot DTI echo-planar imaging (EPI) MRI sequence was acquired with 27 contiguous axial slices of $320 \mu\text{m}$ in thickness. Navigator echoes minimised distortion artefacts and 2 averages increased the SNR. The in-plane resolution was $213 \mu\text{m} \times 213 \mu\text{m}$ at a FOV of $2.24 \text{ cm} \times 2.24 \text{ cm}$ and an acquisition matrix of 96×96 . A partial Fourier acquisition (acceleration factor = 1.35, 23 overscan lines) was used to reduce the acquisition time. 4 dummy scans were used to achieve magnetisation equilibrium. Respiratory-gating was used to reduce motion artefacts. Data were acquired with a b-value of 1000 s/mm^2 applied over 30 isotropically-distributed diffusion-weighted directions (Jones 30³¹) with 3 b0 images, TR/TE = 8500/18.70 ms, $\delta/\Delta = 4/9 \text{ ms}$. The average acquisition time was 1 hour.

Deterministic Tractography. Post-processing of diffusion MRI images was conducted using ExploreDTI (version 4.8.3) software³² as previously described in Steventon *et al.*⁵. Briefly, images were corrected for distortions due to motion, eddy currents and field inhomogeneity³³ and any rotations applied were also applied to the encoding vector³⁴ and the signal intensity was modulated by the Jacobian determinant of the transformation³⁵. Images were corrected for contamination due to atrophy-related free water¹⁵.

Whole-brain deterministic tracking was conducted using a home-written software plugin to perform damped Richardson-Lucy deconvolution³⁶ (DRL), a spherical deconvolution approach capable of resolving crossing fibres. The tracking algorithm estimated the fibre orientation distribution function (fODF) at each seed point and propagated in 0.05 mm steps along this direction, with an angle threshold of 40° . Three-dimensional corpus callosum reconstructions were extracted from the whole-brain tractograms using multiple ROIs drawn manually in native space by a single blinded operator (JJS). An initial ROI was drawn on the mid-sagittal plane; the analysis was restricted to corpus callosal fibres using two additional 'AND' gate ROIs (which segment fibres that traverse both ROIs) drawn in the sagittal plane in line with the medial cingulum in both hemispheres (Fig. 4). Mean tensor-based metrics (FA, MD, AD, RD) and free water fraction were obtained.

Behaviour Assessment. At 20 months of age, mice were assessed for motor deficits in open field, rotarod and spontaneous locomotor activity.

The Open field test. The open field test was conducted using Ethovision Pro version 2.3.19 software (Noldus Information Technology, Netherlands) to investigate anxiety-related and exploratory behaviour. Total locomotion, average time spent moving, velocity and rearing frequency was measured in a square test arena ($81 \times 81 \text{ cm}$) containing 9 equally-spaced quadrants using a camcorder (Sanyo CCD camera) over a 20 minute period.

Rotarod. The rotarod test³⁷ was used to assess motor coordination, balance and endurance^{38,39}. Mice were trained and tested on the accelerating rotarod (3.1 cm diameter) apparatus (Ugo Basile Research Apparatus, Varese, Italy). Training consisted of two 5-minute trials on 2 consecutive days; the training protocol involved 15 seconds of fixed speed, followed by a period of accelerating speed, with each successive period increasing in duration. During training, when mice fell off the rod they were placed back on until the full time had elapsed. There were 2 trials on the testing day (the day after the training day), with the speed of revolutions increasing from 4 to 44 r.p.m over a maximum period of 300 s. The two trials were 15 minutes apart. The latency to fall was recorded for each trial.

Locomotor activity. To measure spontaneous locomotor activity over the diurnal cycle, mice were transferred to clear Perspex activity chambers (40 cm × 24 cm × 18 cm) containing food and water for 27 hours. The chambers were fitted with 8 infra-red sensors and the total number of beam breaks made in 5-minute intervals was recorded on MED Associate hardware and MED-PC® software (Vermont, USA). Lights were on a 12-hour timer to avoid experimenter interference (light phase [18:00–05:59]; dark phase [06:00–17:59]). Transfer/habituation activity was measured during the first 2 hours; circadian-related activity was assessed over 24 hours (from hour 3 to 27) after allowing for acclimatisation.

Perfusion. Mice were terminally anaesthetised via intraperitoneal injection of Euthatal (0.1 ml), and then perfused with phosphate buffered saline (PBS, 60 ml) followed by 4% paraformaldehyde (PFA, 150 ml) in PBS (pH 7.3) at a flow rate of 30 ml/min. The skulls underwent post-fixation in 4% PFA in PBS overnight and were transferred to a 25% sucrose solution.

Histology. After *ex vivo* imaging, brains were removed from the skulls and transferred to a 25% sucrose solution until they sank. Brains were bisected at the midline.

Immunohistochemistry. From the left hemisphere, coronal sections of 40 µm were cut on a freezing sledge microtome and stored at −20 °C in tissue cryoprotective solution. All sections were stained at the same time with a 1 in 6 series; sections were first placed in tris buffered saline (pH = 7.4) and washed twice. Solochrome cyanine was used to identify myelin and thus differentiate grey matter from white matter. The tissue was hydrated by serial washes in 100%, 95% and 70% ethanol and distilled water for 5 minutes each and then immersed for 35 minutes in solochrome cyanine solution. Sections were thoroughly washed and differentiation was carried out in 10% Iron Alum for 2–3 minutes, halted by thorough washing. Sections were dehydrated by serial washes in 70%, 95% and 100% ethanol for 2 minutes each, cleared in xylene, and cover-slipped with DPX mounting medium (RA Lamb, Eastbourne, UK).

Cortical measurements. Cortical thickness measurements may provide unique information not captured by cortical volume alone^{40,41}. Changes in cortical thickness may reflect a change in the size, density and arrangement of neurons, dendritic arborisation, myelination change, and neuroglia, therefore cortical thickness can provide unique and important information about the effects of HD not captured by cortical volume alone. Previous work in HD has shown that with increased disease progression, changes were more evident in cortical thickness measures compared to cortical.

Cortical thickness was measured on approximately the same coronal sections for both the MRI images and the prepared brain sections (Fig. 3). Analysis was conducted using Analyze software (version 10.0) for the MRI images and using a Leica microscope at a 5x objective with background correction for uneven illumination for the mounted brain sections. Cortical thickness was measured in primary motor cortex (M1) at approximately Bregma 1.10mm, 0.14 mm, −0.22mm and −1.06 mm.

Electron microscopy. 200 µm thick sections were cut from the right hemisphere on a Leica vibrating-blade microtome (VT1000 S) and stored at 4 °C in 0.1M PBS + azide. The tissue was post-fixed in 2% osmium tetroxide (90 minutes), then dehydrated in isopropanol (50%, 70%, 90%, 2 × 100%, 10 minutes each). Following this, the tissue was infiltrated with embedding resin (50% in isopropyl alcohol for 30 minutes, pure resin 4 × 1 hour, TAAB Laboratories) and then cured for 16 hours at 60 °C. Ultra-thin sections (80 nm) were cut and collected on 300-mesh copper grids, and post-section stained with 4% uranyl acetate and then with Reynolds' lead citrate. Sections were examined using a Philips CM12 transmission electron microscope (TEM) operated at 80 kV (FEI Ltd, Cambridge) at 4,400x magnification. From each section, 5 images were acquired using a MegaView III digital TEM camera and iTEM software (Soft Imaging System GmbH, Münster, Germany), resulting in a total of 75 images (10 mice [5 *Hdh*^{Q150/Q150}, 5 *Hdh*^{+/+}] × 3 regions × 5 images per region), image area = 327.5 µm². Image analysis was conducted using ImageJ; all axons in all images were counted and the axon density calculated (no. of axons per µm² tissue) with a minimum of 100 axons counted per region, along with the total number of decompacted axons, defined as those with split myelin and/or with distinct, multiple lanullae layers⁴². Sample images and examples of myelin decompaction are shown in Supplementary Figure 4.

Data Quality Assessments. After visual inspection of the atlas-based segmentation, the globus pallidum and ventricles were removed from the analysis for 2 *Hdh*^{+/+} mice and 2 *Hdh*^{Q150/Q150} mice and the thalamus was removed from the analysis for 1 *Hdh*^{+/+} mouse at 7 months due to imperfect segmentation. For *ex vivo* images, the cortex was excluded from the analyses for 5 *Hdh*^{+/+} mice, due to imperfect segmentation and/or damage to the cortex in sample preparation.

Statistical Analysis. All statistical analysis was performed using SPSS (version 20, IBM, Portsmouth, UK). Extreme outlier values, defined as those over 3 standard deviations from the mean, were excluded case-wise. Due

to outlier removal, animal loss and occasional missing values, the number of animals included for each analysis at different time points varied. For post-hoc analyses, data was corrected for multiple comparisons using the false discovery rate (FDR) at 5%.

It was not possible to assess natural attrition across the lifespan as some mice did not recover from anaesthesia. Instead, a chi-square test examined survival during the first 7 months, and from 7–19 months, separately from survival during the two scan sessions.

Weight was included as a covariate for motor function analyses when Pearson's correlation coefficient between weight and motor performance was greater than 0.3. The assumption of homogeneity of regression slopes was tested; when weight significantly interacted with genotype and the direction of the relationship was the same for *Hdh*^{Q150/Q150} and *Hdh*^{+/+} mice, weight was added as a covariate and both the main effects of genotype and the corrected model, encompassing the contribution of weight, are reported.

Atlas-based segmentation of T2-weighted images. T₂-weighted images were analysed using an automated multi-atlas based parcellation pipeline⁴³. Briefly, the brain was digitally extracted to exclude non-brain tissue by creating a mask from multiple atlas images⁴⁴. The MRM atlas⁴⁵ was selected based on superior parcellation accuracy. The native subject image was globally registered to all atlas images using a block-matching-based symmetric affine registration⁴⁶ and the resulting transformation matrices were inverted and used to propagate the atlas masks to the native image. The resulted brain mask candidates were fused⁴⁷ and this final mask was dilated to include the contrast between brain tissue and CSF. The non-parametric non-uniform intensity normalization technique (N3) was used (see Supplementary Figure 2) and the affinely-aligned atlas images were then non-linearly registered to each mouse image⁴⁸, with the resulting deformation fields used to propagate the labels from atlas space to native space. These labels were fused using the STEPS algorithm⁴⁹. From the labelled images, the caudate putamen, thalamus, globus pallidus, hippocampus, neocortex, cerebellum and ventricles were extracted (Supplementary Figure 2) and the volume calculated. The total *in vivo* brain volume was the summed volume across all ROIs.

References

1. A novel gene containing a trinucleotide repeat that is expanded and unstable on Huntington's disease chromosomes. The Huntington's Disease Collaborative Research Group. *Cell* **72**, 971–983 (1993).
2. Brooks, S. P., Jones, L. & Dunnett, S. B. Comparative analysis of pathology and behavioural phenotypes in mouse models of Huntington's disease. *Brain Res. Bull.* **88**, 81–93 (2012).
3. Dumas, E. M. *et al.* Early changes in white matter pathways of the sensorimotor cortex in premanifest Huntington's disease. *Hum. Brain Mapp.* **33**, 203–212 (2012).
4. Reading, S. A. J. *et al.* Regional white matter change in pre-symptomatic Huntington's disease: a diffusion tensor imaging study. *Psychiatry Res.* **140**, 55–62 (2005).
5. Steventon, J. J., Trueman, R. C., Rosser, A. E. & Jones, D. K. Robust MR-based approaches to quantifying white matter structure and structure/function alterations in Huntington's disease. *J. Neurosci. Methods*, doi: 10.1016/j.jneumeth.2015.08.027 (2015).
6. Rosas, H. D. *et al.* Altered white matter microstructure in the corpus callosum in Huntington's disease: implications for cortical 'disconnection'. *Neuroimage* **49**, 2995–3004 (2010).
7. Marangoni, M. *et al.* Age-related axonal swellings precede other neuropathological hallmarks in a knock-in mouse model of Huntington's disease. *Neurobiol. Aging* **35**, 2382–2393 (2014).
8. Gatto, R. G. *et al.* Analysis of YFP(J16)-R6/2 reporter mice and postmortem brains reveals early pathology and increased vulnerability of callosal axons in Huntington's disease. *Hum. Mol. Genet.* **24**, 5285–5298 (2015).
9. Alexander, A., Hasan, K. M., Lazar, M., Tsuruda, J. S. & Parker, D. L. Analysis of partial volume effects in diffusion-tensor MRI. *Magn Reson Med* **45**, 770–780 (2001).
10. Rattray, I. *et al.* Correlations of behavioral deficits with brain pathology assessed through longitudinal MRI and histopathology in the R6/2 mouse model of HD. *PLoS One* **8**, e60012 (2013).
11. Steventon, J. J. *et al.* In Vivo MRI Evidence that Neuropathology is Attenuated by Cognitive Enrichment in the Yac128 Huntington's Disease Mouse Model. *J. Huntingtons. Dis.* **4**, 149–160 (2015).
12. Lin, C. H. *et al.* Neurological abnormalities in a knock-in mouse model of Huntington's disease. *Hum. Mol. Genet.* **10**, 137–144 (2001).
13. Heng, M. Y., Tallaksen-Greene, S. J., Detloff, P. J. & Albin, R. L. Longitudinal evaluation of the *Hdh*(CAG)150 knock-in murine model of Huntington's disease. *J. Neurosci.* **27**, 8989–8998 (2007).
14. Bayram-Weston, Z., Torres, E. M., Jones, L., Dunnett, S. B. & Brooks, S. P. Light and electron microscopic characterization of the evolution of cellular pathology in the *Hdh*(CAG)150 Huntington's disease knock-in mouse. *Brain Res. Bull.* **88**, 189–198 (2012).
15. Pasternak, O., Sochen, N., Gur, Y., Intrator, N. & Assaf, Y. Free water elimination and mapping from diffusion MRI. *Magn. Reson. Med.* **62**, 717–730 (2009).
16. Wolf, R. C. *et al.* Abnormal cerebellar volume and corticocerebellar dysfunction in early manifest Huntington's disease. *J. Neurol.* **262**, 859–869 (2015).
17. Nopoulos, P. C. *et al.* Cerebral cortex structure in prodromal Huntington disease. *Neurobiol. Dis.* **40**, 544–554 (2010).
18. Pasternak, O. *et al.* Excessive Extracellular Volume Reveals a Neurodegenerative Pattern in Schizophrenia Onset. *J. Neurosci.* **32**, 17365–17372 (2012).
19. Pasternak, O. *et al.* Hockey Concussion Education Project, Part 2. Microstructural white matter alterations in acutely concussed ice hockey players: a longitudinal free-water MRI study. *J. Neurosurg.* **120**, 873–881 (2014).
20. Ofori, E. *et al.* Increased free water in the substantia nigra of Parkinson's disease: a single-site and multi-site study. *Neurobiol. Aging* **36**, 1097–1104 (2015).
21. Di Paola, M. *et al.* Multimodal MRI analysis of the corpus callosum reveals white matter differences in presymptomatic and early Huntington's disease. *Cereb. Cortex* **22**, 2858–2866 (2012).
22. Treuting, P. M. & Dintzis, S. M. *Comparative Anatomy and Histology: A Mouse and Human Atlas*. (Elsevier, 2012).
23. Tabrizi, S. J. *et al.* Predictors of phenotypic progression and disease onset in premanifest and early-stage Huntington's disease in the TRACK-HD study: analysis of 36-month observational data. *Lancet. Neurol.* **12**, 637–649 (2013).
24. Tabrizi, S. J. *et al.* Biological and clinical changes in premanifest and early stage Huntington's disease in the TRACK-HD study: the 12-month longitudinal analysis. *Lancet. Neurol.* **10**, 31–42 (2011).
25. Mehler, M. F. & Gokhan, S. Mechanisms underlying neural cell death in neurodegenerative diseases: alterations of a developmentally-mediated cellular rheostat. *Trends Neurosci* **23**, 599–605 (2000).
26. Godin, J. D. *et al.* Huntingtin is required for mitotic spindle orientation and mammalian neurogenesis. *Neuron* **67**, 392–406 (2010).

27. Mielcarek, M. *et al.* Dysfunction of the CNS-heart axis in mouse models of Huntington's disease. *PLoS Genet.* **10**, e1004550 (2014).
28. Hoffmann, R. *et al.* Progressive hepatic mitochondrial dysfunction in premanifest Huntington's disease. *Mov Disord* **29**, 831–834 (2014).
29. Gargiulo, S. *et al.* Mice anesthesia, analgesia, and care, Part II: anesthetic considerations in preclinical imaging studies. *ILAR J* **53**, E70–E81 (2012).
30. Brooks, S., Higgs, G., Jones, L. & Dunnett, S. B. Longitudinal analysis of the behavioural phenotype in Hdh(CAG)150 Huntington's disease knock-in mice. *Brain Res. Bull.* **88**, 182–188 (2012).
31. Jones, D. K., Horsfield, M. A. & Simmons, A. Optimal strategies for measuring diffusion in anisotropic systems by magnetic resonance imaging. *Magn. Reson. Med.* **42**, 515–525 (1999).
32. Leemans, A., Jeurissen, B. & Sijbers, J. ExploreDTI: a graphical toolbox for processing, analyzing, and visualizing diffusion MR data. *Proc Intl Soc Mag Reson.* (2009).
33. Anand, S. *et al.* Immune response studies with Wuchereria bancrofti vespinal allergen homologue (WbVAH) in human lymphatic filariasis. *Parasitol. Res.* **101**, 981–988 (2007).
34. Leemans, A. & Jones, D. K. The B-matrix must be rotated when correcting for subject motion in DTI data. *Magn. Reson. Med.* **61**, 1336–1349 (2009).
35. Jones, D. K. & Cercignani, M. Twenty-five pitfalls in the analysis of diffusion MRI data. *NMR Biomed.* **23**, 803–820 (2010).
36. Dell'Acqua, F. *et al.* A modified damped Richardson-Lucy algorithm to reduce isotropic background effects in spherical deconvolution. *Neuroimage* **49**, 1446–1458 (2010).
37. Jones, B. J. & Roberts, D. J. The quantitative measurement of motor inco-ordination in naive mice using an accelerating rotarod. *J. Pharm. Pharmacol.* **20**, 302–304 (1968).
38. Alvarez-Fischer, D. *et al.* Characterization of the striatal 6-OHDA model of Parkinson's disease in wild type and alpha-synuclein-deleted mice. *Exp Neurol* **210**, 182–193 (2008).
39. Schallert, T., Fleming, S. M., Leasure, J. L., Tillerson, J. L. & Bland, S. T. CNS plasticity and assessment of forelimb sensorimotor outcome in unilateral rat models of stroke, cortical ablation, parkinsonism and spinal cord injury. *Neuropharmacology* **39**, 777–787 (2000).
40. Qiu, L. *et al.* Regional increases of cortical thickness in untreated, first-episode major depressive disorder. *Transl. Psychiatry* **4**, e378 (2014).
41. Winkler, A. M. *et al.* Cortical thickness or grey matter volume? The importance of selecting the phenotype for imaging genetics studies. *Neuroimage* **53**, 1135–1146 (2010).
42. Payne, S. C., Bartlett, C. A., Harvey, A. R., Dunlop, S. A. & Fitzgerald, M. Chronic swelling and abnormal myelination during secondary degeneration after partial injury to a central nervous system tract. *J. Neurotrauma* **28**, 1077–1088 (2011).
43. Ma, D. *et al.* Automatic structural parcellation of mouse brain MRI using multi-atlas label fusion. *PLoS One* **9**, e86576 (2014).
44. Leung, K. *et al.* Automated brain extraction using multi-atlas propagation and segmentation (MAPS). *8TH IEEE Int. Symp. Biomed. Imaging: From nano to macro.* 2053–2056 (2011).
45. Ma, Y. *et al.* A three-dimensional digital atlas database of the adult C57BL/6J mouse brain by magnetic resonance microscopy. *Neuroscience* **135**, 1203–1215 (2005).
46. Ourselin, S., Roche, A., Prima, S. & Ayache, N. Block matching: A general framework to improve robustness of rigid registration of medical images. *Proc MICCAI Int Conf Med Image Comput Assist Interv.* **1935**, 557–566 (2000).
47. Warfield, S. K., Zou, K. H. & Wells, W. M. Simultaneous truth and performance level estimation (STAPLE): an algorithm for the validation of image segmentation. *IEEE Trans. Med. Imaging* **23**, 903–921 (2004).
48. Modat, M. *et al.* Fast free-form deformation using graphics processing units. *Comput Methods Programs Biomed* **98**, 278–284 (2010).
49. Jorge Cardoso, M. *et al.* STEPS: Similarity and Truth Estimation for Propagated Segmentations and its application to hippocampal segmentation and brain parcellation. *Med Image Anal* **17**, 671–684 (2013).

Acknowledgements

We wish to thank Chris Von Ruhland at the Electron Microscopy Unit (Cardiff University) for preparation and processing of the EM sections and the Wellcome Trust for funding this work. D.K.J. is supported by a Wellcome Trust New Investigator Award.

Author Contributions

J.J.S. wrote the manuscript and conducted the data collection and analysis. E.Y. conducted the electron microscopy analysis, Z.B.W. advised on the *ex vivo* analyses, M.D. developed and implemented the automated segmentation pipeline, under the supervision of M.M., J.C., S.O. and M.L. A.S. assisted with data collection and sample preparation, A.E.R., R.C.T. and D.K.J. jointly supervised the work. All authors reviewed the manuscript.

Additional Information

Supplementary information accompanies this paper at <http://www.nature.com/srep>

Competing financial interests: The authors declare no competing financial interests.

How to cite this article: Steventon, J. J. *et al.* Longitudinal *in vivo* MRI in a Huntington's disease mouse model: Global atrophy in the absence of white matter microstructural damage. *Sci. Rep.* **6**, 32423; doi: 10.1038/srep32423 (2016).



This work is licensed under a Creative Commons Attribution 4.0 International License. The images or other third party material in this article are included in the article's Creative Commons license, unless indicated otherwise in the credit line; if the material is not included under the Creative Commons license, users will need to obtain permission from the license holder to reproduce the material. To view a copy of this license, visit <http://creativecommons.org/licenses/by/4.0/>

© The Author(s) 2016